



*Look, what we can do for you
with our amazing
Dental Implant techniques*

@Dr. Ajay Dental Clinic & Research Centre, Agra, India
Dr. Ajay Vikram Singh Dr. Sunita Singh
(Implant surgeon) (Cosmetic dentist)

Case-1

Patient's problems & desires: A very Young guy from Dubai with jolly nature lost most of the teeth due to gum infections and rest were very much affected. He was not able to chew properly and smile with his badly looking teeth. He expressed desire to have fixed implanted teeth which should not only be strong enough to chew but also be nicely looking to improve his smile and raise his confidence which has gone really down due to his badly looking teeth.

Treatment done: All his teeth except two lower canines were extracted and implants placed at the same time into the extraction sockets to avoid additional surgery to insert implants. Rest of the teeth sockets were grafted using bone augmentation materials to avoid bone loss due to socket healing. A set of teeth were fixed over the implants in the same trip (Immediate implantation with immediate restoration) as the provisional one so that patients can not only keep on chewing the food of his choice but also to keep his look with a pleasant smile.

Patient visited us again after 6 months when his all the tissues including bone had completely healed and mineralised and his implants are ready for the final set of teeth. On second trip, the provisional set of teeth was replaced by the final more stronger and beautifully looking set of teeth. All teeth were fixed on implants except lower front 6teeth which were fixed on his healthy canines. Before and after comparative results can be easily seen in the pics below showing strong and beautifully looking implanted teeth and extremely enhanced confident smile of the patient.



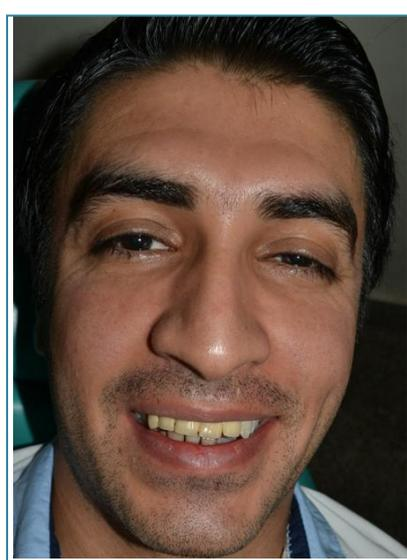

Before



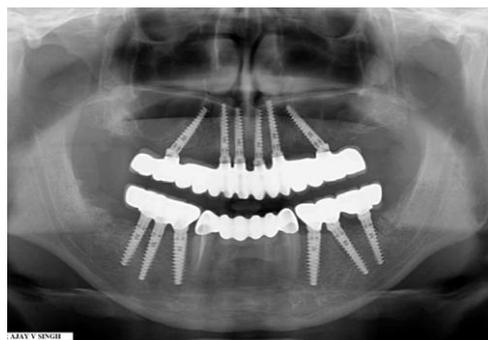

Dental Implanted teeth in X ray



After final teeth implantation

Case-2

Patient's problems & desires: A Young guy from Australia with losing natural dentition due to severe gum infections reported with almost all mobile teeth, inability to chew and unpleasant smile. He was not able to chew properly and smile with his badly looking teeth. He expressed desire to remove and replace his all badly looking and diseased teeth and replacement with implanted new teeth. He desired to finish whole treatment in one trip, if possible to save his money and time.

Treatment done: All his teeth were extracted and implants placed at the same time into the extraction sockets to avoid additional surgery to insert implants. A final set of teeth were fixed over the implants in the same trip (Immediate implantation with immediate restoration). Treatment finished in one trip of 7 days and patient left our centre with strong set of implanted teeth with beautifully looking pleasant smile.

Patient visited us again after 6 months when his all the tissues including bone had completely healed and mineralised and his implants are ready for the final set of teeth. On second trip, the provisional set of teeth was replaced by the final more stronger and beautifully looking set of teeth. All teeth were fixed on implants except lower front 6teeth which were fixed on his healthy canines. Before and after comparative results can be easily seen in the pics below showing strong and beautifully looking implanted teeth and extremely enhanced confident smile of the patient.



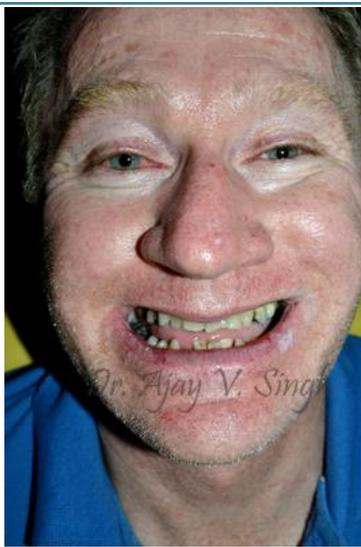

Before



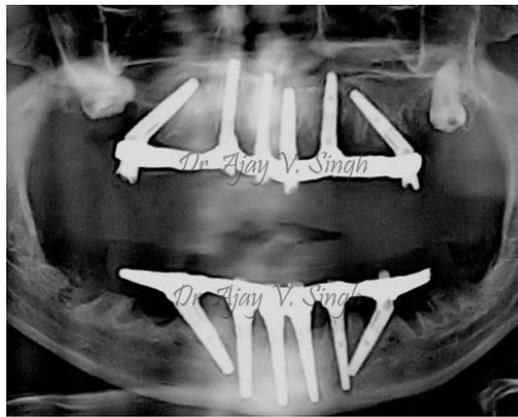

Dental Implanted teeth in X ray



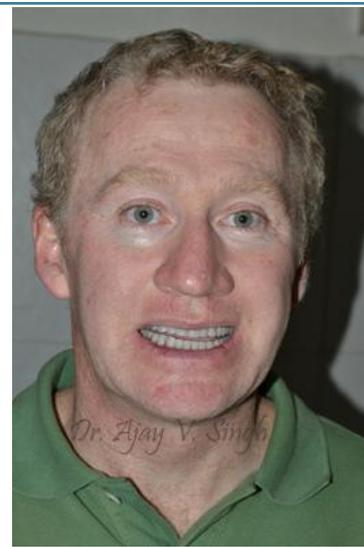

After final teeth implantation

Case-3

Patient's problems & desires: An Indian lady lost natural dentition due to severe gum infections reported with almost all mobile teeth, inability to chew and unpleasant smile. She expressed desire to remove and replace his all badly looking and diseased teeth and replacement with implanted new teeth.

Treatment done: All his teeth were extracted and implants placed at the same time into the extraction sockets to avoid additional surgery to insert implants. A final set of teeth were fixed over the implants.

Before and after comparative results can be easily seen in the pics below showing strong and beautifully looking implanted fixed teeth and extremely enhanced confident smile of the patient.



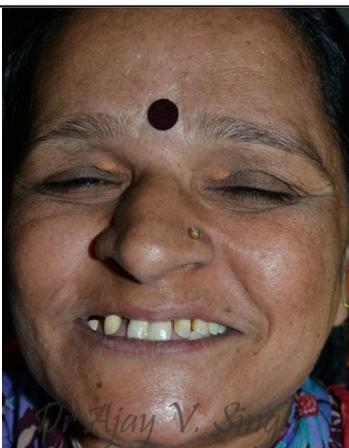

Before



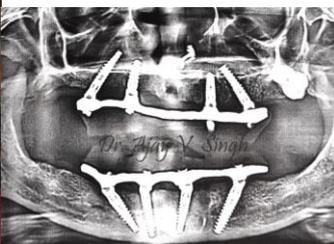

Dental Implant in X ray



After final teeth implantation

Case-4



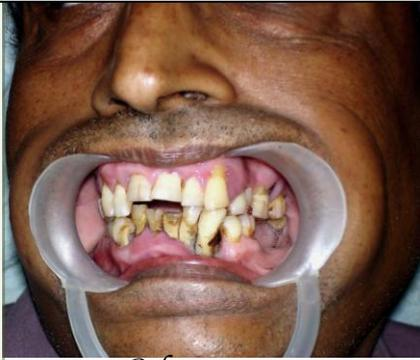

Before



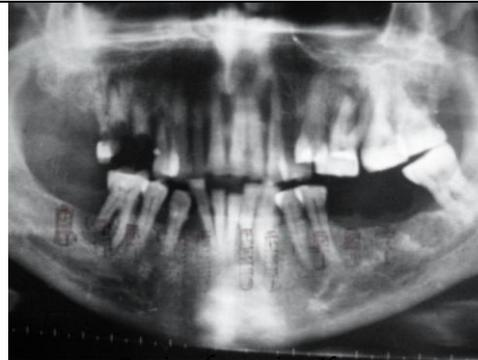

Pre-implantation X ray



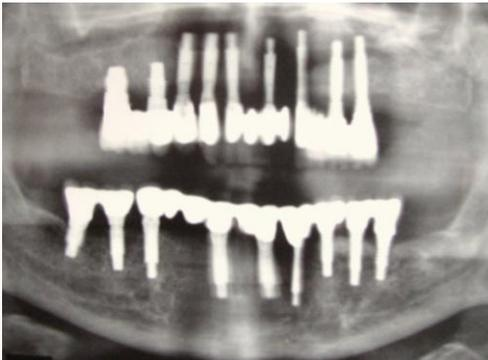

Dental Implant in X ray



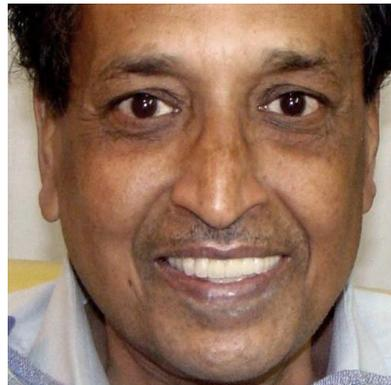

After final teeth implantation

Patient's problems & desires: losing natural dentition due to severe gum infections reported with almost all mobile teeth, inability to chew and unpleasant smile. Expressed desire to remove and replace his all badly looking and diseased teeth and replacement with implanted new teeth.

Treatment done: All his teeth were extracted and implants placed. A final set of ceramic teeth were fixed over the implants.

Before and after comparative results can be easily seen in the pics below showing strong and beautifully looking implanted fixed teeth and extremely enhanced confident smile of the patient.

Case-5

Patient's problems & desires: An old age diabetic patient lost his all teeth almost 10 years back due to severe gum infections. Was not able to chew with all the removable set of dentures he got fabricated at various dental centres. His health was continuously day by day getting down due to inability to chew and take the required nutritious diet to maintain the good health.. Expressed desire to get rid of his loose dentures and giving him fixed teeth on implants.

Treatment done: All on 4 procedure was done for him and he received fixed set of teeth on the very first day on implants and allowed to chew the food of his choice from very first day. Before and after comparative results can be easily seen in the pics below showing strong and beautifully looking implanted fixed teeth and extremely enhanced confidence and health of the patient.



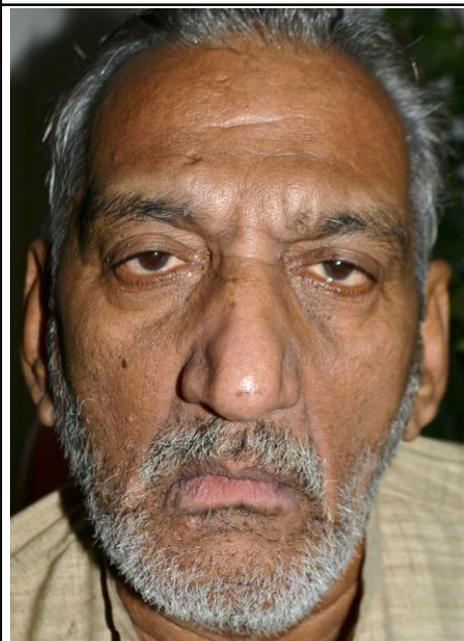

Before implant treatment



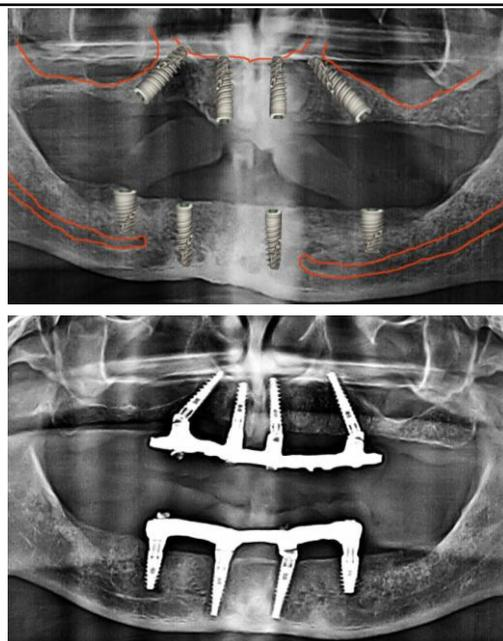

pre and post implantation X rays



After final teeth implantation

These are only few cases presented here in this flyer to make you aware of the kind of implant treatment we are giving to our patients who are seeking for full mouth/full arch fixed prosthesis on implants . There are countless such cases who have been treated at our centre with implanted prosthesis and received the implant treatment with a great satisfaction and our dentists changed their life in respect to their standard of living, raised confidence, and healthy beautiful smile. There are so many other implant prosthetic options we are offering to treat various problems of our patient.



For more Information and appointment, please contact @

**Dr. Ajay Dental Clinic @ Research Centre,
Church Road, Agra, India**

Ph:--+91-562-4010263

Web: www.dentalimplantclinicindia.com

Mail: drajaydentalclinic@gmail.com